The Effects of *Taraxacum officinale* L. and *Berberis vulgaris* L. Root Extracts on Carbon Tetrachloride Induced Liver Toxicity in Rats

Fallah Huseini H (Ph.D.)^{1*}, Zareei Mahmoudabady A (Ph.D.)², Ziai SA (Ph.D.)³, Mehrazma M (Ph.D.)⁴, Alavian SM (M.D.)⁵, Kianbakht S (Ph.D.)¹, Mehdizadeh M (Ph.D.)⁶

1- Department of Pharmacology and Applied Medicine, Institute of Medicinal Plants ACECR, Karaj, Iran

2- Department of Biochemistry, Baqviatallah University of Medical Sciences, Tehran, Iran

3- Department of Pharmacology, Faculty of Medicine, Shahid Beheshti University, Tehran, Iran

4- Department of Pathology Iran University of Medical Sciences, Tehran, Iran
5- Research Center for Gastroenterology and Liver Diseases, Baqiyatallah University of Medical Sciences, Tehran, Iran
6- Department of Anatomical Sciences, Cellular and Molecular Research Center,

Iran University of Medical Sciences Tehran, Iran

*Corresponding author: Department of Pharmacology, Institute of Medicinal Plants, ACECR, Karaj-Qazwain Freeway, Supa Boulevard, Jahade- Daneshgahi Research Society, Karaj, Islamic Republic of Iran Tel: +98-261-4764010-19, Fax: +98-261-4764021

E-mail: huseini fallah@yahoo.com

Receive: 24 Nov. 2009

Acceptance: 10 March 2010

Abstract

Background: Taraxacum officinale and Berberis vulgaris have long been used as herbal remedies for treatment of a variety of complaints including liver dysfunction and gallbladder disease. However scientifically reliable data are needed to verify their minimum effective doses.

Objective: In present study, the effects of *Taraxacum officinale* L. and *Berberis vulgaris* L. root extracts at the different doses 10, 20 and 30 times higher than average dose (THD) used in traditional systems of medicines were tested against carbon tetrachloride (CCl₄) induced liver toxicity in rats.

Methods: The root extracts of *T. officinale* at doses of 250, 500 and 750 mg/kg/day and *B. vulgaris* at doses of 300, 600 and 900 mg/kg/day, relative to 10, 20 and 30 THD average doses used in traditional systems of medicines were prepared by dissolving dry extracts in 5% dimethyl sulfoxide in distilled water. Eighty male Wistar rats, 5 months old, were divided in 8 groups of 10 rats each. Liver intoxication was induced in 7 groups by intraperitoneal injection of 1 ml/kg of 1:1 CCl4 in olive oil for two successive days. One group was kept as control and six different doses of medicinal plants extracts were administered to six groups simultaneously with CCl₄ administration. After three days the serum levels of ALT, AST and ALP, liver tissue glutathione level and catalase activities as well as liver tissue microvesicular steatosis and pericentral coagulation necrosis were determined.

Results: In control group the blood levels of ALT, AST, ALP and liver tissue injury were increased whereas the serum GSH level and catalase activity decreased significantly after 3 days

of beginning of carbon tetrachloride liver toxicity as compared to normal group. In *T. officinale* treated group at the dose of 750 mg/kg/day, the serum ALT and ALP levels and in *B. vulgaris* at the dose of 900 mg/kg/day, the serum ALP levels reduced significantly as compared to control group. The liver micro vesicular steatosis was inhibited significantly in both groups at the doses of 30 THD as compared to control group.

Conclusion: In the present study administration of *T. officinale* and *B. vulgaris* root extracts at with 30 THD ameliorated CCl₄ induced liver damage.

Keywords: Taraxacum officinale, Berberis vulgaris, Medicinal plants, Liver toxicity, Carbon tetrachloride

DOR: 20.1001.1.2717204.2010.9.33.23.9

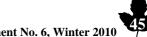

Introduction

A number of medicinal plants including T. officinale and B. vulgaris root extracts have been used by traditional medical practitioners for treatment of liver disorders for centuries [1, 2]. T. officinale and B. vulgaris roots are the main components of several herbal hepatotprotective preparations [3, 4]. In the folk medicine of many countries T. officinale is combined with other herbs to treat hepatitis and to enhance body immune response [1]. The European Scientific Cooperative on Phytotherapy recommends T. officinale roots for restoration of hepatic and biliary function, dyspepsia, and loss of appetite [5]. Some modern naturopathic physicians assert that T. officinale can detoxify the liver and gallbladder, reduce side effects of medications by the liver, and relieve metabolized symptoms associated with liver disease [6]. All parts of the Berberis vulgaris plant have long been used as a herbal remedy for the treatment of a variety of complaints including dysfunction. gallbladder liver disease. diarrhea, indigestion and urinary tract diseases [1, 7, 8]. The hepatoprotective effects of T. officinale and berberine extracted from B. vulgaris have been reported in experimental studies with different and some in very high doses [8 -11]. In the present study, to investigate the hepatoprotective effects of T. officinale and B. vulgari root extracts at lowest effective doses, three different doses of each extract were tested against CCl₄ induced liver toxicity in rats.

DOR: 20.1001.1.2717204.2010.9.33.23.9]

Materials and Methods Chemicals

Dimethyl sulfoxide (DMSO), ERBA test kits, sulphosalicylic acid, 5,5'-dithio-bis (2nitrobenzoicacid), ethylenediaminetetraacetic acid (EDTA), bovine serum albumin, CCl₄,



GSH, 2-thiobarbituric acid, and other reagents of the highest grade were purchased from Sigma Chemical Co. (St. Louis, MO). All chemicals were used without further purification.

Animals

Eighty 230-250 g male Wistar rats aged 5 months were purchased from Shahid Beheshti University animal house, Tehran, Iran. The animals were maintained under a daily controlled 12 / 12 hr light dark cycle at 23°C and 50% humidity with free access to rat chow and water. All animals received humane care in compliance with the guidelines of the Institutional Ethical Committee of ACECR, Tehran Iran.

Medicinal plants extracts

Preparation of dry hydro-alcoholic (80%) extracts of T. officinale, B. vulgaris roots were performed by Institute of Medicinal Plant Tehran Iran. Briefly the plants materials were powdered and immersed in hydro-alcoholic (80%) solvent for 24 hours and filtered. Repeat the procedure twice more and mixed the filtrate. Concentrate the filtrate in rotary instrument and then dry it in frieze dryer. The herbal extracts dry powders were dissolved in DMSO in distilled 5% water. Three concentrations of each extract were prepared according to 10, 20, 30 THD average doses used in traditional medicine i.e. 250, 500 and 750 mg/kg/day for T. officinale root extracts respectively and 300, 600 and 900 mg/kg/day for B. vulgaris root extracts respectively.

Experimental protocol Administration of CCl₄ and plant extracts

The total 80 rats were divided into eight groups of 10 animals each. One group was kept as normal and liver damage was induced in 7 groups by intra-peritoneal injection of 1 ml/kg body weight of 1:1 carbon tetrachloride in olive oil for two successive days according to modified Zimmerman method [12]. Rats without CCl₄ treatment (normal group) received an equal volume of olive oil in the same manner. One of the 7 intoxicated groups was kept as control and herbal extracts were administered to other 6 groups. The herbal extracts were injected intraperitonealy for three days following carbon tetrachloride administration.

Experimental design

Normal group: Rats in this group received intraperitoneal injections of vehicles i.e. olive oil and DMSO in distilled water.

Control group: The CCl₄ treated rats received DMSO in distilled water as vehicle for three days.

T. officinale groups: *T.* officinale root extract at the doses of 250, 500 and 750 mg/kg/day was administered to three groups for three days.

B. vulgaris groups: *B.* vulgaris root extract at the doses of 300, 600 and 900 mg/kg/day was administered to three groups for three days.

Serum biochemical study

Three days after induction of liver damage with CCl₄ and medicinal plants extracts treatment, the blood samples were collected from the animal's hearts under chloroform anesthesia. The serum liver enzymes including ALT, AST, and ALP levels were estimated in all groups by International Federation of Clinical Chemistry (ERBA test kits) method [13, 14] and expressed as international units per liter (IU/L).

Liver anti-oxidative study Sample preparation

Immediately after the blood samples were collected under chloroform anesthesia, the animals were sacrificed and the residual blood in liver as much as possible was removed by ice cold 0.9% NaCl perfusion and then liver was removed from the body. The isolated livers were weighed and kept at -80°C as soon as possible until use. For the assays of liver tissue GSH level and catalase activity, a part of liver was homogenized in 9 volumes of icecold 0.15 M KCl containing 1.0 mM EDTA using a glass homogenizer with a Teflon pestle. The homogenate was sonicated on ice twice for 30 s and centrifuged at 12,000 g for 15 min at 4°C. The supernatant was dialyzed against 100 volumes of the same buffered solution at 4°C for 60 min.

Determination of GSH level and catalase activity in liver tissue

The liver tissue reduced GSH levels were determined by the method of Jollow et al [15]. Briefly, the supernatant samples were kept at 4°C for at least 1 hour and then centrifuged at 1200 g for 5 minutes at 4°C. The assay mixture contained 0.1 ml filtered aliquot, 2.7 ml phosphate/EDTA buffer (0.1 M, pH 7.4) and 0.2ml of 5,5'-dithio-bis (2-nitrobenzoic acid) in a total volume of 3.0 ml. The yellow color developed was read immediately at 412 on a spectrophotometer. At each nm determination, a standard curve of GSH was prepared. The catalase activity was measured by Bergmeyer method [16]. The enzymatic method of H₂O₂ decomposition was used for determination of catalase activity. The protein in the liver tissue samples was measured by using bovine serum albumin as a standard according to method of Lowry et al [17].



Determination of liver tissue histopathological injury

Small pieces of liver were removed and fixed in 10% buffered formalin for 24 hour, then dehydrated in ascending grades of alcohol cleared in xylene and embedded in paraffin wax (58 - 60%) all in automatic tissue processors. Sections were cut at 3µm, double stained with hematoxylin - eosin and examined light under the microscope. The microvesicular steatosis and pericentral coagulation necrosis were determined as indication of CCl₄ induced liver injury. The microvesicular steatosis pericentral and coagulation necrosis were graded as 0 for no injury, grade 1 for low or below 30% injury, grade 2 for moderate or 30- 60% injury and

grade 3 for severe or above 60% injury [18].

Statistical analysis

All values obtained are expressed as mean \pm SD. All data were analyzed by SPSS ver.11.5. The group's data means were compared by one-way analysis of variance and Tukey's post hoc test. The level of significance was set at <0.05.

Results

The serum liver enzymes levels, liver tissue GSH levels and catalase activities are given in table 1 and the data of liver histopathological injury are given in table 2.

 $Table \ 1 - The \ serum \ liver \ enzymes \ levels \ and \ liver \ tissue \ catalase \ activities \ and \ GSH \ levels \ in \ normal \ and \ CCl_4$

treated rat groups						
Groups of 10 rats	Aspartate transaminase (U/L)	Alanine transaminase (U/L)	Alkaline phosphatase (U/L)	Glutathione (nM/mg protein)	Catalase (U/mg protein)	
Normal	112 ± 23	63 ± 12	340 ± 57	22.87 ± 4.3	19.31 ± 4.1	
Control	1561 ± 196	1225 ± 254	1200 ± 223	10.72 ± 1.0	13.29 ± 3.6	
<i>T. officinale</i> 250 mg/kg/day	1530 ± 132	1100 ± 192	1215 ± 199	11.33 ± 2.2	13.23 ± 1.8	
<i>T. officinale</i> 500 mg/kg/day	1344 ± 173	1052 ± 201	1012 ± 174	13.78 ± 1.9	13.95 ± 0.8	
<i>T. officinale</i> 750 mg/kg/day	$946\pm71^{\ast}$	763±91	$565 \pm 47^{**}$	13.71 ± 1.0	13.33 ± 1.9	
<i>B. vulgaris</i> 600 mg/kg/day	1403 ± 148	1361 ± 255	1216 ± 232	13.21 ± 1.4	14.05 ± 2.4	
<i>B. vulgaris</i> 300 mg/kg/day	1312 ± 115	1249 ± 161	1312 ± 218	11.55 ± 1.9	13.05 ± 2.9	
<i>B. vulgaris</i> 900 mg/kg/day	1510 ± 105	1231 ± 178	$604\pm51^*$	14.31 ± 2.1	13.55 ± 2.1	

Values are given as Mean \pm SD. p<0.01^{*}, p<0.0001^{**} as compared to control group.

The medicinal plants treated groups were compared to control group.

Table 2- The liver tissue histipathologie	cal injury parameters in normal and CCl ₄ treated rat groups.

Tuble 2 The nyer ussue insurptition great injury parameters in normal and e ert incured fat groups.					
Groups of 10 rats	Microvesicular Steatosis (%)	Pericentral Coagulation necrosis (%)			
Normal	0.222 ± 0.01	0.111 ± 0.01			
Control	2.83 ± 0.40	2.50 ± 0.54			
T. officinale 750 mg/kg/day	$1.82 \pm 0.16^{**}$	2.33 ± 0.81			
B. vulgaris 900 mg/kg/day	1.83 ± 0.31 *	2.52 ± 0.74			
····	0.004** 1 1				

Values are given as Mean \pm SD. p<0.01^{*}, p<0.001^{**} as compared to control group. The medicinal plants treated groups were compared to control group.



Serum liver enzymes

In control group, a significant increase in serum alanine aminotransferase (ALT), aspartate aminotransferase (AST), and alkaline phosphates (ALP) concentration (1561 \pm 196 U/l, 1225 \pm 254 U/l and 1200 \pm 223 U/l, respectively) were recorded three days after CCl₄ administration as compared to the normal group (112 \pm 23 U/l, 63 \pm 12 U/l and 340 \pm 57 U/l respectively). The statistical comparisons of these two groups were not showed in Table 1.

In *T. officinale* and *B. vulgaris* root extracts treated groups at the doses of 10 and 20 THD the serum liver enzymes levels did not differ as compared to the control group.

In *T. officinale* root extract treated group at the dose of 750 mg/kg/day (30 THD) the serum AST and ALP levels (946 \pm 71 and 565 \pm 47 respectively) were significantly reduced (p<0.01 and p<0.0001 respectively) as compared to the control group.

In *B. vulgaris* root extract treated group at the dose of 900 mg/kg/day (30 THD) the serum ALP level (604 ± 51) were significantly reduced (p<0.01) as compared to control group.

Liver tissue GSH level and catalase activity

In control group, a significant decrease in liver tissue GSH level and catalase activity occurred three days after CCl₄ administration $(10.72 \pm 1.0 \text{ nmol/mg} \text{ protein and } 13.29 \pm 3.6 \text{ U/mg}$ protein respectively), that were significantly lower as compared to the normal CCl₄-untreated group $(22.87 \pm 4.3 \text{ nmol/mg} \text{ protein and } 19.31 \pm 4.1 \text{ U/mg} \text{ protein}$ respectively).

In both *B. vulgaris* and *T. officinale* root extracts treated groups with different doses of plants extracts treatment, liver GSH level and catalase activity didn't differ significantly as compared to the control group (Table 1).

Liver histopathological injury

Severe microvesicular steatosis and pericentral coagulation necrosis were observed in control group $(2.83 \pm 0.40 \text{ and } 2.50 \pm 0.54 \text{ respectively})$, as compared to the normal group $(0.222 \pm 0.01 \text{ and } 0.111 \pm 0.01 \text{ respectively})$. The microvesicular steatosis and pericentral coagulation necrosis were not determined in *T. officinale* and *B. vulgaris* root extracts treated groups at the doses of 10 and 20 THD due to high serum liver enzyme levels in these groups same as control group.

The microvesicular steatosis in *T. officinale* and *B. vulgaris* root extracts treated groups at the doses of 30 THD were 1.82 ± 0.16 and 1.83 ± 0.31 respectively which were significantly lower (p=0.001 and p=0.002 respectively), as compared to the control group. The pericentral coagulation necrosis was not changed in both herbal extracts treated groups as compared to the control group (Tab. 2).

Discussion

Carbon tetrachloride is a well-known hepatotoxin and exposure to this chemical induced oxidative stress to many body tissues evidenced by deactivation of superoxide dismutase, catalase, and glutathione peroxides enzymes [19-21]. CCl₄ induced acute liver injury is characterized by liver cell necrosis and steatosis resulting in elevation of serum liver enzymes levels including alanine aminotransferase, aspartate aminotransferase and alkaline phosphatase [12].

In the present study, CCl₄ administration to rats caused severe hepatic tissue injury evidenced as microvesicular steatosis and pericentral coagulation necrosis as well as significantly elevated levels of serum liver enzymes and decrease in liver tissue GSH level and catalase activities.



The Effects of ...

Administration of T. officinale, and B. vulgaris root extracts at 10 and 20 times of human doses (THD) to CCl₄ treated groups, did not influence the liver toxicity, where as at higher dose i.e. 30 THD to two groups of rats attenuated the liver toxicity as indicated by lowering liver enzyme levels and amelioration of histopathological changes in the liver tissue. Both medicinal plants treatments at doses of 10, 20 and 30 THD did not influence the liver tissue GSH level and catalase activities in the present study. The underlying mechanism for hepatoprotective effects of T. officinale, and B. vulgaris root extracts remains to be elucidated.

T. officinale root extract is a rich source of vitamins A, B complex, C, and D, as well as minerals such as iron, potassium, and zinc as well as phytosterols and bitter constituents like taraxecerin and taraxcin [22]. B. vulgaris root extract also contain isoquinoline alkaloids such as berberine, as well as carbohydrates, organic acids, some vitamins, polyphenolic compounds, pectin, tannin, mineral elements [23]. However, the presence of these chemicals in T. officinale and B. vulgaris may produce metabolic changes in favor of liver protection. anti-inflammatory The and antioxidant activities of T. officinale and antioxidant. cytoprotective and hepatoprotective properties of B. vulgaris have also been reported in experimental studies [24-27].

In the present study, the liver protective effects of *T. officinale* and *B. vulgaris* root extracts were observed without significant effects on the liver tissue GSH level and catalase activity as markers of body antioxidative defense system. These indicate that protective effects on CCl₄ induced liver injury observed in this study may not be only due to anti-oxidative activities of the two extracts as demonstrated in other studies [9, 27].

It is established that several oxidative metabolic disturbances well as as inflammation and regeneration are involved in the tissue damage following CCl₄ induced acute liver injury [19]. However, the observed effects of T. officinale and B. vulgaris root extracts against CCl₄ intoxication in present study may be due to the direct or indirect favorable effects of the plants chemical constituents such as flavonoids and phytosterols as well as vitamins and minerals on liver cellular metabolism, inflammation and regeneration [28, 29].

In conclusion, *T. officinale* and *B. vulgaris* root extracts at 30 THD prevented CCl₄ induced hepatotoxicity in rats. In addition, the present findings indicate that administration of *T. officinale* and *B. vulgaris* root extracts at the doses of 30 THD to CCl₄ intoxicated rats, prevent hepatotoxicity without significant influence on hepatic antioxidant properties. Further studies are required to evaluate the efficacy of combined administration of both medicinal plant extracts at different doses in experimental studies.

Acknowledgements

This study was supported by a research grant 1297-33-24/8/1385 from the ACECR Deputy of Research, Tehran, Iran. We thank the administration of the Institute of Medicinal Plants for their support in providing the necessary facilities for conducting this study.

Downloaded from jmp.ir on 2025-07-09



References _____

1. Schuppan, Jia DJ, Brikhaus B and Hahn EG. Herbal products for liver disease: A therapeutic challenge for the new millennium. *Hepatology* 1999; 30: 1099 - 104.

2. Chevallier. A. *The Encyclopedia of Medicinal Plants* Dorling Kindersley. London 1996, pp: 87 - 90.

3. Foster S and Tyler VE. Tyler's Honest Herbal: A Sensible Guide to the Use of Herbs and Related Remedies. 4th Ed. The Haworth Herbal Press, NY. 1999.

4. Gruenwals J. PDR for Herbal Medicines. 1St Ed. Montvale. NJ: Medical Economics Company, Inc. 1998, pp: 234 - 8.

5. European Scientific Cooperative on Phytotherapy. *Taraxaci radix* (dandelion). *Monographs on the Medicinal Uses of Plant Drugs, Fascicule 2.* Exeter, UK: ESCOP. 1996, pp: 102 - 15.

6. Murray MT. The Healing Power of Herbs: The Enlightened Person's Guide to the Wonders of Medicinal Plants. 2nd ed. Rocklin, Calif: Prima Publishing; 1995.

7. Haji Sharifi A. Berberis vulgaris. Herbal Medicine Secrets. *Noskh-e-Shafa*. 3rd ed. Hafez Novin Press. Tehran Iran. 1949; 587-9.
8. Arayne MS, Sultana N and Bahadur SS. The berberis story: *Berberis vulgaris* in therapeutics. *Pak. J. Pharm. Sci.* 2007; 20 (1): 83 - 92.

9. Cho SY, Park JY, Park EM, Choi MS, Lee MK, Jeon SM, Jang MK, Kim MJ and Park YB. Alternation of hepatic antioxidant enzyme activities and lipid profile in streptozotocin-induced diabetic rats by supplementation of dandelion water extract. *Clin Chim Acta.* 2002; 317 (1-2): 109 - 17.

10. Ivanovska N and Philipov S. Study on the anti-inflammatory action of *Berberis vulgaris* root extract, alkaloid fractions and pure alkaloids. *Int. J. Immunopharmacol.* 1996; 18 (10): 553 - 61.

11. Janbaz KH and Gilani AH. Studies on preventive and curative effects of berberine on chemical-induced hepatotoxicity in rodents. *Fitoterapia* 2000; 71 (1): 25 - 33.

12. Zimmerman H J. Hepatotoxicity. The adverse effects of drugs and other chemicals on the liver. In: Carbon Tetrachloride. New York: Appleton-Century-Crofts. 1979; 198-217.

13. Schumann G, Bonora R, Ceriotti F, Clerc-Renaud P, Ferrero CA, Férard G and Franck PF. International Federation of Clinical Chemistry and Laboratory Medicine (IFCC). Methods for the measurement of catalytic concentrations of enzymes. Part 3. IFCC method for alanine aminotransferase. *Clinica Chimica Acta*. 1980; 105: 145 – 72.

14. Recommendations of the German Society for Clinical Chemistry. Standardisation of methods for the estimation of enzyme activities in biological fluids. Experimental basis for the optimized standard conditions. *Z Klin Chem Klin Biochem.* 1972; 10: 281 – 91.

15. Jollow DJ, Mitchell JR, Zampaglione N and Gillette JR. Bromobenzene-induced liver necrosis. Protective role of glutathione and evidence for 3, 4-bromobenzene oxide as the hepatotoxic metabolite. *Pharmacology* 1974; 11 (3): 151 - 69.

16. Bergmeyer HU. Zur Mesung von Katalase-Activitäten. *Biochem. Zeit.* 1955; 327: 255 – 8.



The Effects of ...

17. Lowry OH, Rosebrough NH, Farr AD and Randall RJ. Protein measurement with the Folin reagent. J. Biol. Chem. 1951; 193: 265 – 73.

18. Kumar V, Abbas AK and Fausto N. Pathologic Basis of disease. 7th ed. Philadelphia. Saunders. 2005, pp: 25 - 6.

19. Ahmad FF, Cowan DL and Sun AY. Detection of free radical formation in various tissues after acute carbon tetrachloride administration in gerbil. *Life Science* 1987; 41: 2469 – 75.

20. Puranik, SR, Hayes JS, Julie Long RN and Mata M. Liver Enzymes as Predictors of Liver Damage Due to Blunt Abdominal Trauma in Children. *South. Med. J.* 2002; 95 (2): 203 - 6.

21. Szymonik-Lesiuk S, Czechowska G, Stryjecka-Zimmer M, Słomka M, Madro A, Celiński K and Wielosz M. Catalase, superoxide dismutase, and glutathione peroxidase activities in various rat tissues after carbon tetrachloride. *J. Hepatobiliary Pancreat. Surg.* 2003; 10: 309 - 15.

22. Schütz K, Carle R and Schieber A. *Taraxacum*--a review on its phytochemical and pharmacological profile. *J. Ethnopharmacol.* 2006; 107 (3): 313 - 23.

23. Imanshahidi M and Hosseinzadeh H. Pharmacological and therapeutic effects of Berberis vulgaris and its active constituent, berberine. *Phytother. Res.* 2008; 22: 999-1012.

24. Jeon HJ, Kang HJ, Jung HJ, Kang YS, Lim CJ, Kim YM and Park EH. Antiinflammatory activity of *Taraxacum* *officinale. J. Ethnopharmacol.* 2008; 115 (1): 82 - 8.

25. Cordatos E. *Taraxacum officinale*. In: Murray M and Pizzorno J. A Textbook of Natural Medicine. Seattle Bastyr University Press; 1992, pp: 421 - 4.

26. Pozniakovskii VM, Golub OV, Popova DG and Kovalevskaia IN. The use of barberry berries in human nutrition. *Vopr. Pitan.* 2003; 72 (4): 46 - 9.

27. Tomosaka H, Chin YW, Salim AA, Keller WJ, Chai H and Kinghorn AD. Antioxidant and cytoprotective compounds from *Berberis vulgaris* (barberry). *Phytother. Res.* 2008; 22 (7): 979 - 81.

28. Wu Y, Yang L, Wang F, Wu X, Zhou C, Shi S, Mo J and Zhao Y. Hepatoprotective and antioxidative effects of total phenolics from Laggera pterodonta on chemical-induced injury in primary cultured neonatal rat hepatocytes. *Food Chem. Toxicol.* 2007; 45: 1349 - 55.

29. Tasaduq SA, Singh K, Sethi S, Sharma SC, Bedi KL, Singh J, Jaggi BS and Johri RK. Hepatocurative and antioxidant profile of HP-1, a polyherbal phytomedicine. *Hum. Exp. Toxicol.* 2003; 22: 639 - 45.

30. Hudec J, Burdová M, Kobida L, Komora L, Macho V, Kogan G, Turianica I, Kochanová R, Lozek O, Habán M and Chlebo P. Antioxidant capacity changes and phenolic profile of Echinacea purpurea, nettle (*Urtica dioica* L.), and dandelion (*Taraxacum officinale*) after application of polyamine and phenolic biosynthesis regulators. *J. Agric. Food Chem.* 2007; 55: 5689 - 96.

Downloaded from jmp.ir on 2025-07-09

